

Dental Erosion Diagnosis, Risk Assessment, Prevention, Treatment

In collaboration with: Carolina Ganß Elmar Hellwig

With case reports from: Carola Imfeld Nadine Schlueter Patrick R. Schmidlin Olivier O. Schicht Thomas Attin Anne Grüninger

> With a foreword by: Reinhard Hickel



London, Berlin, Chicago, Tokyo, Barcelona, Beijing, Istanbul, Milan, Moscow, New Delhi, Paris, Prague, São Paulo, Seoul Singapore and Warsaw



Translated from the original in German titled Dentale Erosionen: Von der Diagnose zur Therapie (ISBN: 978-3-938947-08-1).

British Library Cataloguing in Publication Data

Dental erosion : diagnosis, risk assessment, prevention, treatment.1. Teeth--Erosion.I. Lussi, Adrian. II. Jaeggi, Thomas.617.6'3-dc23

ISBN-13: 978-1-85097-218-1



Quintessence Publishing Co. Ltd, Grafton Road, New Malden, Surrey KT3 3AB, United Kingdom www.quintpub.co.uk

Copyright © 2011 Quintessence Publishing Co. Ltd

All rights reserved. This book or any part thereof may not be reproduced, stored in a retrieval system, or transmitted in any form or by any means, electronic, mechanical, photocopying, or otherwise, without prior written permission of the publisher.

Editing: Quintessence Publishing Co. Ltd, London, UK Layout and Production: Janina Kuhn, Quintessenz Verlags-GmbH, Berlin, Germany Printed and bound in Germany



Editors and authors

Prof. Dr. med. dent. Adrian Lussi University of Bern Department of Preventive, Restorative and Pediatric Dentistry Freiburgstrasse 7 CH-3010 Bern, Switzerland

Dr. med. dent. Thomas Jaeggi University of Bern Department of Preventive, Restorative and Pediatric Dentistry Freiburgstrasse 7 CH-3010 Bern, Switzerland

Prof. Dr. med. dent. Thomas Attin University of Zürich Center of Dental Medicine Clinic of Preventive Dentistry, Periodontology and Cariology Plattenstrasse 11 CH-8032 Zürich, Switzerland Prof. Dr. med. dent. Carolina Ganß Justus-Liebig University Giessen Center for Dental, Oral and Maxillofacial Surgery Clinic of Conservative and Preventive Dentistry Schlangenzahl 14 D-35392 Giessen, Germany

Dr. med. dent. Anne Grüninger University of Bern Department of Preventive, Restorative and Pediatric Dentistry Freiburgstrasse 7 CH-3010 Bern, Switzerland

Prof. Dr. med. dent. Elmar Hellwig University Medical Center Freiburg Clinic for Dental, Oral and Maxillofacial Surgery Department of Operative Dentistry and Periodontology Hugstetter Straße 55 D-79095 Freiburg, Germany



Dr. med. dent. Carola Imfeld University of Zürich Center of Dental Medicine Clinic of Preventive Dentistry, Periodontology and Cariology Plattenstrasse 11 CH-8032 Zürich, Switzerland

Dr. med. dent. Olivier O. Schicht University of Zürich Center of Dental Medicine Clinic of Preventive Dentistry, Periodontology and Cariology Plattenstrasse 11 CH-8032 Zürich, Switzerland Dr. med. dent. Nadine Schlueter Justus-Liebig University Giessen Center for Dental, Oral and Maxillofacial Surgery Clinic of Conservative and Preventive Dentistry Schlangenzahl 14 D-35392 Giessen, Germany

PD Dr. med. dent. Patrick R. Schmidlin University of Zürich Center of Dental Medicine Clinic of Preventive Dentistry, Periodontology and Cariology Plattenstrasse 11 CH-8032 Zürich, Switzerland



Content

Chapter 1	Introduction (A. Lussi, Th. Jaeggi)1
Chapter 2	Diagnosis of erosion (A. Lussi, C. Ganß, Th. Jaeggi)
Chapter 3	Prevalence, incidence, and localization of erosion (Th. Jaeggi, A. Lussi)
Chapter 4	Etiology and risk assessment (A. Lussi, Th. Jaeggi)
Chapter 5	Prevention of erosion (A. Lussi, E. Hellwig, Th. Jaeggi)
Chapter 6	Dental erosion in children (Th. Jaeggi, A. Lussi)
Chapter 7	Restorative and reconstructive treatment of erosions (Th. Jaeggi, A. Lussi)
	Case report 1: Direct resin composite restorations in combination with orthodontic therapy (C. Imfeld)78
	Case report 2 : Direct resin composite restorations (N. Schlueter) 82

Content	Ale Roch
	Case report 3: Composite reconstructions with a splint technique (P. R. Schmidlin, O. O. Schicht, Th. Attin)
	Case report 4: Reconstructions with direct resin composite splint technique and ceramic crowns (O. O. Schicht)
	Case report 5: Direct resin composite restorations and indirect resin composite overlays (C. Imfeld)95
	Case report 6: Indirect resin composite overlays and direct resin composite reconstructions (N. Schlueter, U. Tischler)
	Case report 7: Direct resin composite restorations and crowns (C. Imfeld)105
	Case report 8: Direct resin composite restorations, ceramic overlays, and veneer crowns (A. Grüninger)
	Case report 9: Composite overlays, direct resin composite reconstructions, and ceramic crowns (C. Imfeld)116
Appendix	References 121
	Index 129



Foreword

In the last several decades, there has been a remarkable caries decline in developed countries. This is mainly due to improved oral hygiene and fluorides. However, in the last 25 years in particular, in groups with a higher socioeconomic level, health awareness has increased and diet has changed. More and more people are consuming more acidic drinks and juices, and eating fruits or salads with vinegar dressing. These behavior changes and additional factors cause increasing loss of hard tooth tissues by erosion. One problem is that not only the patients but also many dentists do not have sufficient knowledge about this topic and how to prevent and treat this disease.

This book captures the prevalence and multifactorial reasons for erosive tooth substance loss, including the diagnosis, severity index and incidence, progression, and risk factors. Prevention of erosion and therapy adjusted to risk and age, including deciduous teeth, are also covered. This book is illustrated with excellent clinical pictures and step-bystep instructions for the daily practice.

The task of bringing together the current knowledge and understanding of erosion requires exceptional authors with wide-ranging expertise, and an acknowledged and formidable reputation in the field of erosion. Adrian Lussi fits this profile perfectly and he is to be congratulated on having conceived, planned, and edited this book.

The book can be recommended to all practitioners, students, and teachers as a valuable guide for diagnosis, treatment, and prevention of erosion. All those who read and digest the contents of this book will be enlightened and encouraged to widen the scope of their clinical practice and to treat this disease more efficiently with the aim of serving the needs and expectations of patients to the best possible advantage.

Prof. Dr. Reinhard Hickel, Munich



Introduction

Adrian Lussi and Thomas Jaeggi

The relevance of dental erosion - tooth demineralization without the involvement of bacteria - has increased substantially over recent years. This fact is supported not only by daily observation in dental practice, but also by the large number of academic publications on the subject. In the 1970s, fewer than five publications per year addressed dental erosion, whereas this had doubled to approximately 10 a year in the 1980s. In the late 2000s, there were more than 100 publications on the topic every year. This striking number reflects several factors, including the declining occurrence of caries in recent decades, which has allowed erosion to gain prominence, and altered dietary habits, which have had a marked effect. The consumption of soft drinks has tripled since the late 1980s. Additionally, the manner of consumption has changed, particularly by children and young adults (sipping, sucking on bottles, and through teeth). The increasing occurrence of erosion can be considered a direct consequence of those factors.

The pH of foods and beverages is also of importance; however, it would be wrong to attribute the etiology of erosions to one single factor, where it is clearly a multifaceted process. This book discusses all these aspects with an audience of both students and practitioners in mind. The checklist printed on the next page presents a tool for a systematic approach in examination for dental erosion and its prevention. One chapter collecting contributions by researchers in various university clinics on therapeutic measures shows the full breadth of options and resources currently available for the treatment of dental erosion.

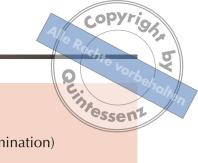

Health

Reflux/vomiting

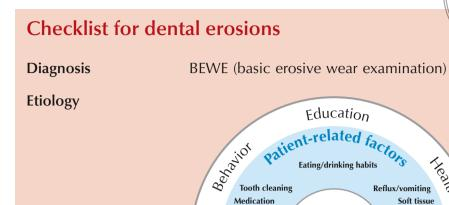

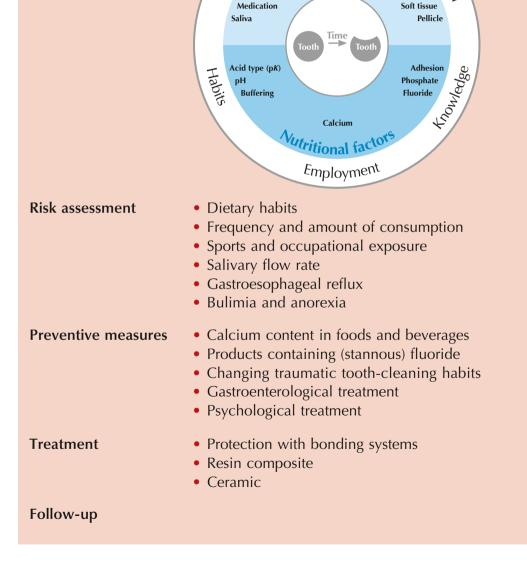

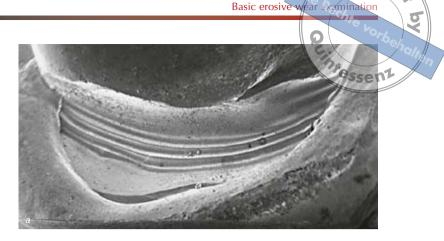

Fig 2-16a Scanning electron microscope image of a wedge-shaped defect. The sharp edges and striation caused by toothbrush bristles are clearly visible.

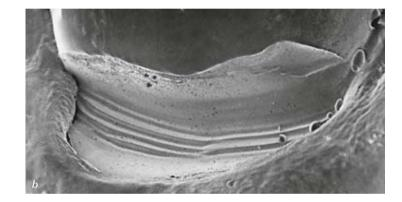

Fig 2-16b Same patient, 4 years later. Because of inadequate brushing techniques, the tooth substance has further deteriorated.

Basic erosive wear examination

When erosions are clinically observable or if an increased risk is indicated, the patient should be thoroughly examined. The BEWE is a short examination that efficiently allows erosions to be quantified (Tables 2-1 and 2-2).¹ BEWE allows the rapid detection and evaluation of acid defects. It is easy to use and offers recommendations regarding preventive and restorative measures (Table 2-3). With the exception of the third molars, teeth are being tested for acid damage vestibularly and occlusally, as well as orally.

The recommendations for ensuing treatment measures are only guidelines, as opinions differ considerably among experts, and social factors can play a role. Examples of patient treatments are given in Chapter 7. BEWE takes into account the entire loss of

opyrigh

ly orally on the maxillary incisors.¹⁷ Figure 6-2 summarizes the distribution of erosions in adolescents between 8 and 17 years of age in various studjes.^{6–8,10–14,17,18,20,23,27–29,37,38,40}

Clinical appearance

The initial stages of dental erosion are difficult to diagnose for both primary and permanent teeth because surface demineralization of enamel does not result in discernible surface softening. Vestibular erosions have a silk or dulsurface appearance initially, progressing into indentations and ridges in the enamel. Affected dentin often has a persisting marginal enamel ridge. As on permanent teeth, occlusally, rounded cusps are formed with bowl-shaped defects into the dentin. At a later stage, the surface morphology completely disappears. Oral erosions mainly occur in the maxillary incisors (Figs 6-3 and 6-4).^{49,68}

opyrigh

Clinical appearance

Fig 6-3a Exfoliated primary molar, vestibular view. A typical advanced stage erosion is visible occlusally, with complete disappearance of surface morphology and extensive dentin exposure. There are pronounced indentations, a rounded enamel surface, and no sharp edges.

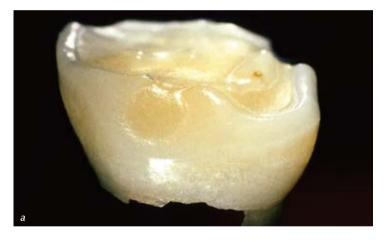

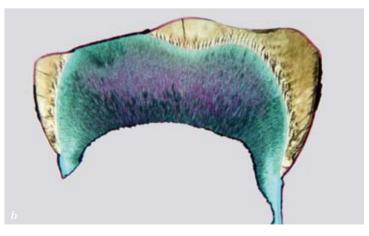

Fig 6-3b The molar in histologic cross-section. The morphology of the crown is rounded and presents no sharp edges. Affected dentin is clearly visible.



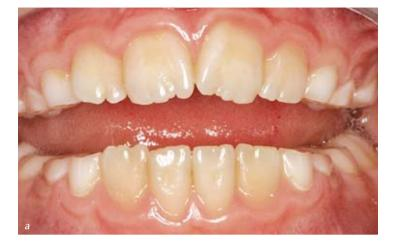

Fig 6-4a Frontal view of mixed dentition. Deciduous teeth show considerable erosive substance loss.

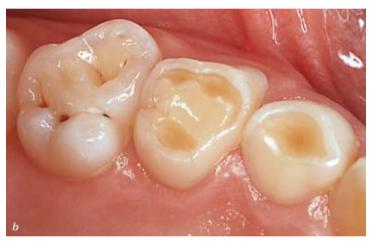

Fig 6-4b In the 1st quadrant for the same patient, there is severe loss of substance affecting teeth 53 and 54 incisally and occlusally; tooth 55 is less affected, merely showing initial loss of surface structure. The basic erosive wear examination (BEWE; see Chapter 2) for the 1st and 2nd sextants is grade 3.

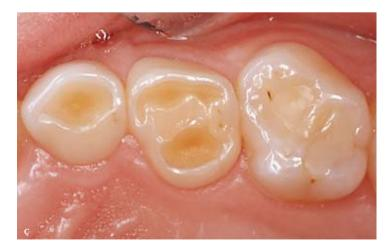

Fig 6-4c A similar clinical image is seen in the 2nd quadrant in this patient. The 2nd and 3rd sextants both are BEWE grade 3.

Fig 6-4d The situation is practically identical in the 3rd quadrant. Again, teeth 3 to 5 are affected. Another typical feature of erosion is the overlapping edges of the resin composite filling, which occurs because it has greater acid resistance than enamel (Chapter 7).

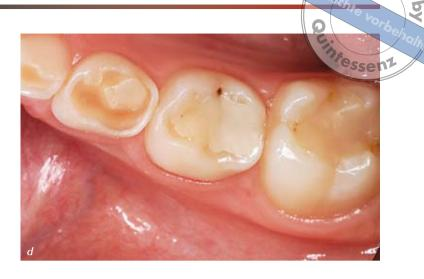

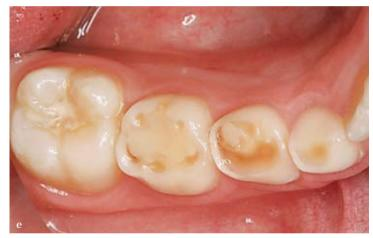

Fig 6-4e The 4th quadrant shows similar features, with clearly visible advanced erosions in teeth 83, 84, and 85. There is characteristic cupping and loss of surface morphology with affected dentin in all three teeth.

copyrigh,

Clinical appearance



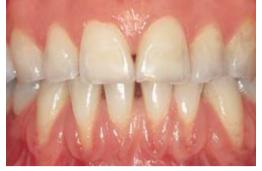

Fig 7-125 Initial frontal view with vestibular erosions in maxillary teeth and gingiva recession in mandible.

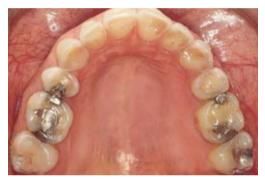

Fig 7-126 Initial view of the maxilla, with generalized erosions and localized attrition in anterior teeth.

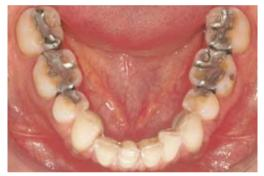

Fig 7-127 Initial view of the mandible, with generalized erosions and localized attrition in anterior teeth.

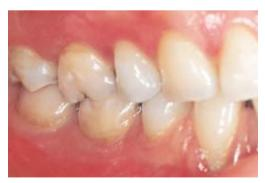

Fig 7-128 Initial right lateral view with erosions.

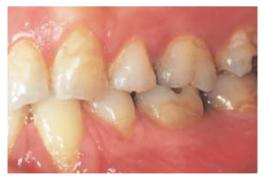

Fig 7-129 Initial left lateral view with erosions.

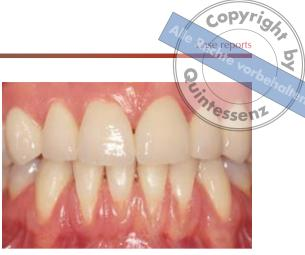

Fig 7-130 Frontal view with full ceramic crowns in teeth 13 to 23 and direct resin composite filling buccally in tooth 33.

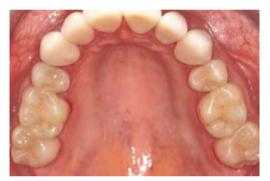

Fig 7-131 Maxilla after direct resin composite reconstructions of lateral teeth.

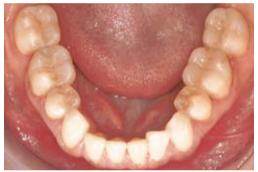

Fig 7-132 Mandible after treatment of teeth 37, 36, 46, and 47 with resin composite overlays and direct resin composite reconstructions in teeth 35 to 45.

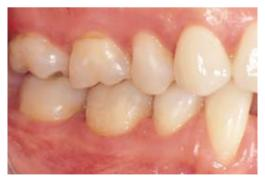

Fig 7-133 Right lateral view with resin composite overlays in teeth 46 and 47 as well as direct resin composite reconstructions in remaining lateral teeth.

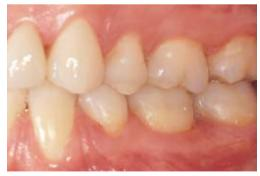

Fig 7-134 Left lateral view with resin composite overlays in teeth 36 and 37 and direct resin composite reconstructions in remaining lateral teeth. Teeth 37 to 33 included resin composite fillings buccally.



Index

A

abrasion 3, 8, 10, 41, 42, 49, 62, 72 abrasivity 42 acid 41 types 42 contact 46 acidic food and beverages 24, 31, 61, 62 acidic fume 46 adhesive system 69, 70 alcohol 46 alcoholic 47 anorexia 39, 53, 56 prevalence 40 symptoms of frequent vomiting 40 athletes 47 attrition 3, 7, 8, 10, 41, 49, 91, 95, 97

B

BEWE (basic erosive wear examination) 3, 11–16, 49, 66brushing technique 58buffering capacity 41, 42, 52

bulimia 39, 91 symptoms of frequent vomiting 40 bulimia nervosa 53, 56

C

calcium 42, 45, 46, 55, 56 calcium fluoride 58 caries 8, 9, 58 case history 48, 49 ceramic 71–73, 76, 77, 107, 111, 116 crown 91, 92 overlays 101 cerec 70, 71 C-factor 92 checklist 2 cheese 56, 57 chelator 41, 42 chelator properties 41, 42 chemical industry 46 chewing gum 53, 57, 59 citric acid 62, 73 citrus food and beverages 39 clinical appearance 3 clinical examination 52 clinical management 12

Coca-Cola 73 coffee 44 compomer 73 composite 67, 69, 71–79, 82, 83, 86–89, 92, 95, 96, 100, 101, 105, 107, 111, 116, 117 splint 91 CPP-ACP 45, 56, 59 crown 69, 70, 105 cupping 67

D

Dahl principle 74, 105–108 dairy products 44 deciduous dentition 62,66 dental hygiene 57 dentifrice 42, 57 dentin exposure 3 diagnosis 4 dietary case history 49, 50 dietary habits 38, 55 differential diagnosis 3, 8 discoloration 7 drinking method 62 drinks 43-45 drugs 41

E

eating and drinking habits 38 eating disorder 38 enamel ridge 4, 5, 7, 65 enzyme 38, 46 epidemiological 19 epidemiology 61 erosion 9 distribution of 34, 35, 63, 64 etiology 37 extrinsic 39

copyrig

escer

F

Factors general 37, 46 intrinsic 37 nutritional 37, 41 extrinsic 37 patient 37, 38 protective 37 features 4 fluoride 42, 55, 58, 59, 100 frequency of dental erosion 33 fruit 23, 44 fundoplication 56

G

Giomer 73 glass-ionomer cement (GIC) 70–73, 75

Η

hardness change 43, 73 hydrochloric acid 38 hypersensitivity 3, 4, 78, 95, 105 dentin 60, 74 hyposalivation 59

incidence 20, 21 indentations 65 initial stage 4 inlay 70 intrinsic 39 intrinsic acid exposure 56 isotonic drinks 42, 45

J

juice 44, 82, 116

L

layer 58 lemon juice 116 locality 33 localization 33, 63

Μ

management 11, 12 medication 45 mineral water 46 minimally invasive 60, 69, 75, 77, 91 model 49 monitoring 4 mouthrinse 82

0

orange juice 23, 62, 73 orthodontics 78, 79, 81, 105, 113 overlap 10 overlays 69, 70, 95, 100, 107/dssen1 116

copyright Index

Р

pellicle 41, 58 pH 37, 41-45, 48, 72 of beverages 43 24-hour monitoring of 39, 56 phosphate 41, 42, 55 photograph 12, 49 polycarboxylate cement 71, 72 prevalence 19, 20 preventive measures 56, 57, 59 primary molar 65 primary teeth 61 principles of treating erosion 75 progression 19, 21-23, 24, 28, 31, 49, 102 protein 56 proton pump inhibitor 56, 57

Q

questionnaire for dietary habits 50

R

reconstructive method 77 reflux 8, 24, 28, 31, 38–40, 48, 53, 56, 57, 59, 61, 62, 78, 105, 106, 116 symptoms 39 reflux discomfort 38 regurgitation 39 resin composite cements 71, 72 resting saliva 52, 53 restoration 8 restoration overlap 4, 6, 71 restoration material 77 restorative measures 12 restorative material 70–72 longevity 70 alterations 71 risk analysis/assessment 46, 48, 49, 55 roughness 73

S

saliva 41, 52 saliva analysis 49 saliva substitute 59 salivary flow rate 52 saliva buffer capacity 52 saliva production 41 school children 20 sealing 75 soft drink 82 splint 87, 89, 100, 101, 106 splint technique 76, 86, 87, 91 splint therapy 91 sports 47, 48 sports drinks 47, 48, 49, 56, 73, 100 stannous-containing 2, 56, 57, 59, 100 stannous fluoride 59 stimulated saliva 52, 53 sweets 59 swimming pools 48

T

tea 44, 45 teflon foil 89 titanium fluoride (TiF₄) toothbrush 42, 57 soft 42 toothbrushes 58 toothbrushing 57, 58 tooth cleaning 41 tooth hypersensitivity 4 treatment 69 strategies 74 copyrig)

590

V

veneers 69, 76, 111 vertical dimension 95 vomiting 58

W

wait time 57 waxup 87, 88, 101, 106 wedge-shaped defect 10, 11 wine 39, 46, 47 wine taster 46, 47 work place 47

X

xerostomia 59 xylitol 56

Ζ

zinc phosphate cement 71, 72